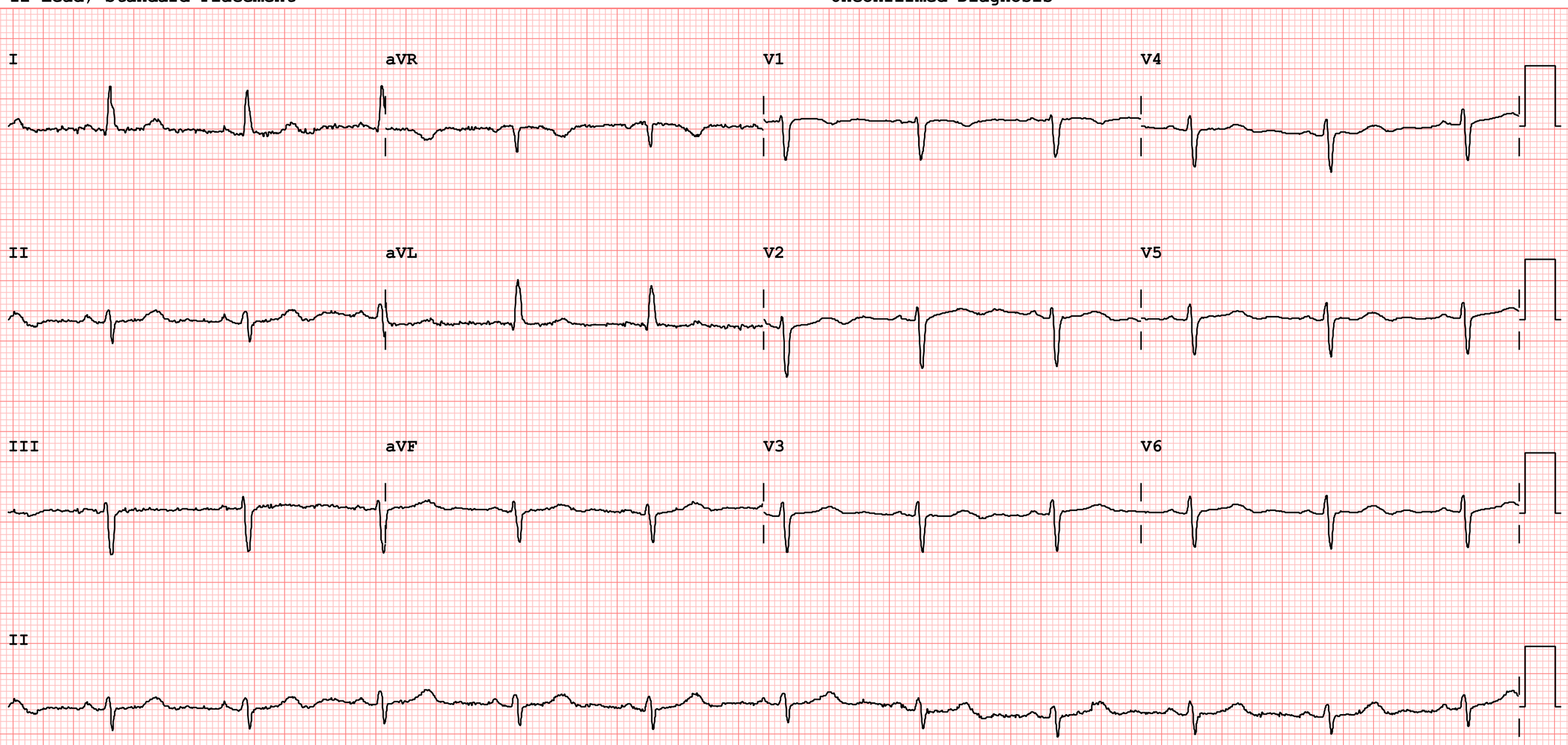
BODA LAKSHMI 26/11/2020 16:51:37

60 Years Female SRINIVASA HEART CENTRE,HNK,WGL.

Rate	67	. SINUS RHYTHM.....normal P axis, V-rate 50- 99
RR	896	. BORDERLINE LEFT AXIS DEVIATION.....QRS axis (-15,-29)
PR	156	. LOW VOLTAGE, PRECORDIAL LEADS.....precordial leads <1.0mV
QRSD	88	. ABNORMAL R-WAVE PROGRESSION, LATE TRANSITION.....QRS area<0 in V5/V6
QT	447	
QTcB	472	
QTcF	464	
--AXIS--		
P	40	
QRS	-29	
T	38	

- BORDERLINE ECG -

12 Lead; Standard Placement Unconfirmed Diagnosis



Device: Speed: 25 mm/sec Limb: 10 mm/mV Chest: 10.0 mm/mV F 60~ 0.15-150 Hz 100B CL P?